

PATIENT PRESENTING CLINICAL SIGNS

Obi Quin History: Abdominal pain when handled. No other signs.

SPECIES Physical Examination: N/A.

Feline Urinalysis: Normal.

CBC: Normal.

BREED Serum Biochemistry: Normal, including fPL.

DSH Radiographic Findings: Moderately dilated intestinal loops.

SEX

MN

AGE

8 years

WEIGHT

11.1 #

INTERPRETED BY

Remo Lobetti, BVSc,
MMedVet (Med), PhD,
Dipl. ECVIM

ULTRASONOGRAPHIC EXAMINATION OF THE ABDOMEN

Urinary System

Full urinary bladder with a normal thickness and appearance of the wall. Normal anechoic urine with no sediment or uroliths evident.

Normal trigone area, proximal urethra, and iliac blood vessels.

Normal iliac lymph nodes. Ureters not visualized.

Normal renal size (left 3.9 cm, right 4.4 cm), echogenic appearance, cortico-medullary differentiation, capsule, and pelvis.

Reproductive System

N/A.

IMAGING PERFORMED BY

A Murphy, CVT

Adrenal Glands

Normal shape, position, echogenic appearance, and size.

HOSPITAL NAME

Wauwatosia Veterinary
Clinic

Spleen

Normal size and echogenic appearance. Smooth homogenous parenchyma, smooth curvi-linear capsule, and normal vasculature. No evidence of inflammatory, neoplastic, infarction, or infiltrative changes noted.

REFERRING VET

Dr Erika Haynes, DVM

Liver

Normal size, echogenic appearance, portal markings, and regular curvilinear capsule. No nodules or masses evident. Small gall bladder containing normal anechoic bile. Normal appearance and thickness of the gall bladder wall. Normal bile duct.

INVOICE

303341

Gastrointestinal

Normal appearance of the stomach, duodenum, small intestine, ileo-cecal junction, and colon with no loss of layering, normal wall thickness and peristaltic activity, and no distension of the lumen.

DATE

8/26/22



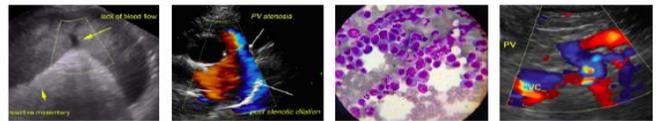

PATIENT *Pancreas*

Obi Quin Normal size and echogenic appearance. Normal echogenic appearance of the mesentery and fat surrounding the pancreas.

SPECIES *Free Abdomen*

Feline No mesenteric lymphadenomegaly.
No ascites.

BREED **ULTRASONOGRAPHIC FINDINGS**

DSH Primary findings:

- None.

MN Secondary findings:

- None.

AGE
8 years

WEIGHT **INTERPRETATION OF THE FINDINGS & FURTHER RECOMMENDATIONS**

11.1 # Normal ultrasound examination of the abdomen.

INTERPRETED BY With the presenting clinical signs, spinal cord disease, hyperesthesia syndrome, and behavioral issues needs to be considered.

Remo Lobetti, BVSc,
MMedVet (Med), PhD,
Dipl. ECVIM

IMAGING PERFORMED BY

A Murphy, CVT

HOSPITAL NAME

Wauwatosia Veterinary
Clinic

The information and recommendations provided are based on the images presented by the referring veterinarian. No evaluation can be communicated regarding pathology that was not visible in the image/video clips provided.

Thank you for this referral. If the clinical or image interpretation does not parallel your findings or if I can be of any further assistance, please contact me.

REFERRING VET

Dr Erika Haynes, DVM

Remo Lobetti, BVSc, MMedVet (Med), PhD, Dipl. ECVIM (Internal Medicine)
rlobetti@mweb.co.za

INVOICE

303341

DATE

8/26/22